

Bhatia Orthodontics
https://bhatiaorthodontics.com

Dr. Sujata Bhatia

## TREATMENT SUMMARY

PATIENT 27-year-old female

CHIEF CONCERN "I am unable to chew my food properly because my teeth don't mesh well."

DIAGNOSIS Right: Class III

Left: Class II

Bilateral posterior crossbite, with anterior open bite. Moderate to severe

crowding in the upper and lower arches.

LENGTH OF TREATMENT 19 months

# OF ALIGNERS USED Upper: 39 Lower: 39

ADDITIONAL TREATMENT None

RETENTION Upper: Vivera®

Lower: Vivera® over bonded lingual



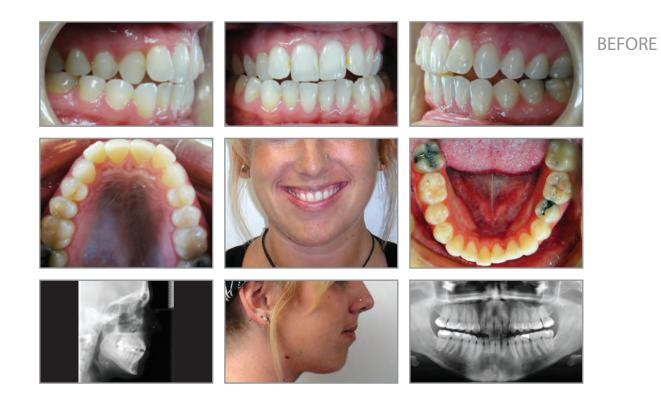

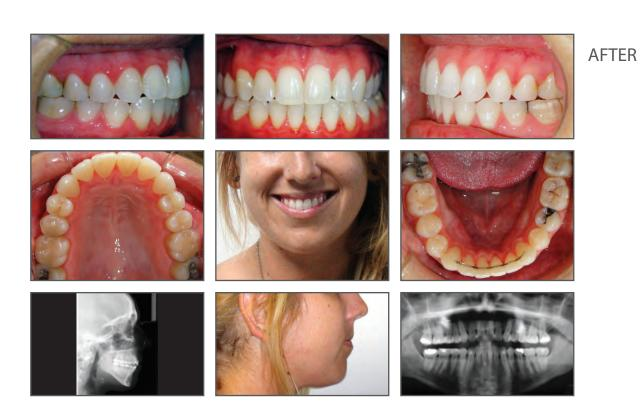

64