



Dr. Sujata Bhatia

Bhatia Orthodontics

<https://bhatiaorthodontics.com>



Treatment Summary

Patient: 15 year-old male

Chief Concern: Crossbite

Diagnosis: Right: Class I
Left: Class II

Anterior and posterior crossbite on the left side, retrognathic mandible, upper midline shifted to the right and lower midline shifted to the left.

Length of Treatment: 26 months

Number of Aligners Used: Upper: 12
Lower: 13

Auxiliaries Used: Rapid palatal expander prior to starting Invisalign treatment. Asymmetrical elastics (right side Class III, left side Class II) throughout the entire treatment.

Retention: Upper: Viverra® retainers
Lower: Viverra® retainers

BEFORE



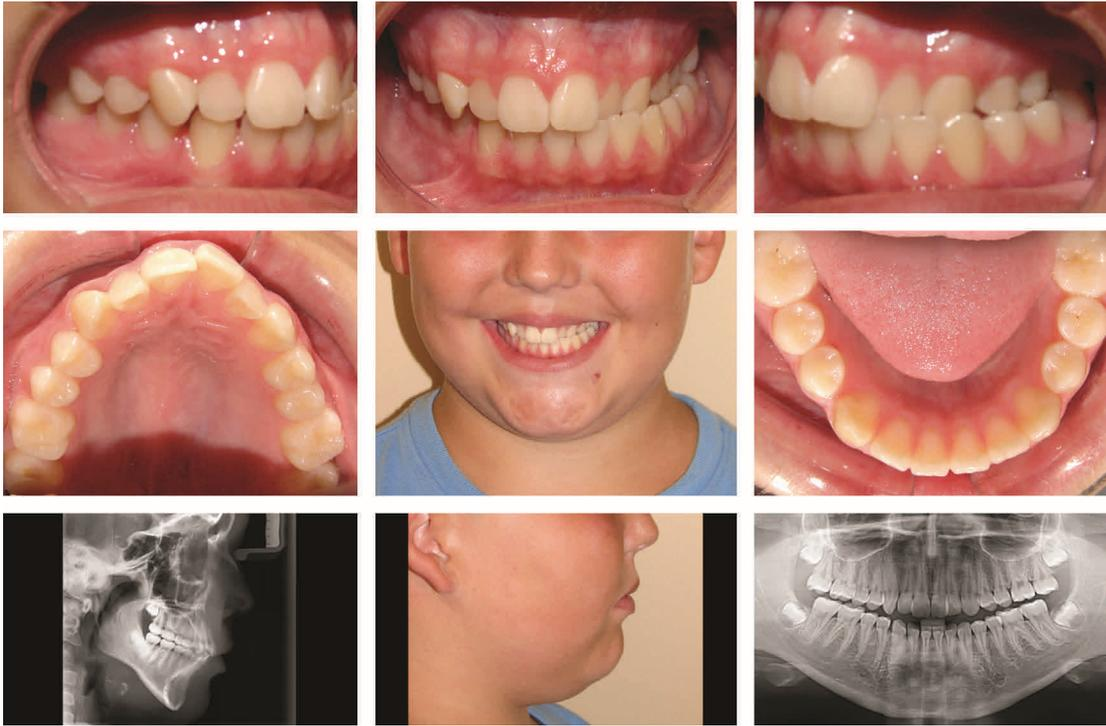

AFTER

