



Dr. Sujata Bhatia

Bhatia Orthodontics

<https://bhatiaorthodontics.com>



Treatment Summary

Patient: 13 year-old female

Chief Concern: "Overlapping front top."

Diagnosis: Right: Class I
Left: Class I

Mild upper and moderate lower crowding, severely closed overbite, moderate overjet from flared upper incisors, and upper midline shifted to the left.

Length of Treatment: 16 months

Number of Aligners Used: Upper: 30
Lower: 30

Auxiliaries Used: None

Retention: Upper: Essix® retainer
Lower: Bonded lingual retainer

BEFORE



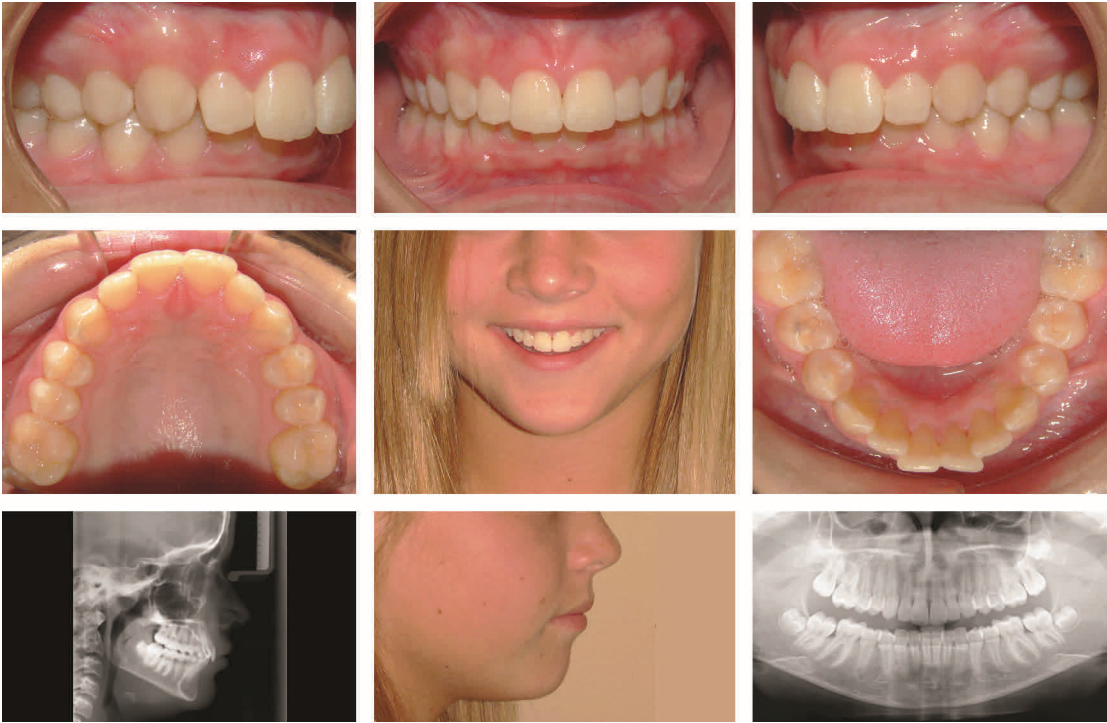

AFTER

