



Dr. Sujata Bhatia  
Bhatia Orthodontics

<https://bhatiaorthodontics.com>

## TREATMENT SUMMARY

**PATIENT** 52-year-old female

**CHIEF CONCERN** A desire to discontinue using the anterior repositioning splint that she had been wearing for over 5 years.

**DIAGNOSIS**  
Right: Class II  
Left: Class II

Patient is unable to function without her anterior repositioning splint. Frequent headaches and jaw soreness.

**LENGTH OF TREATMENT** 26 months

**# OF ALIGNERS USED**  
Upper: 22 + 32  
Lower: 22 + 20

**ADDITIONAL TREATMENT** None. Vertical elastics were avoided, but the lower attachments were left on during the patient's retention phase to ensure that the extrusion achieved was maintained.

**RETENTION**  
Upper: Last aligner  
Lower: Last aligner



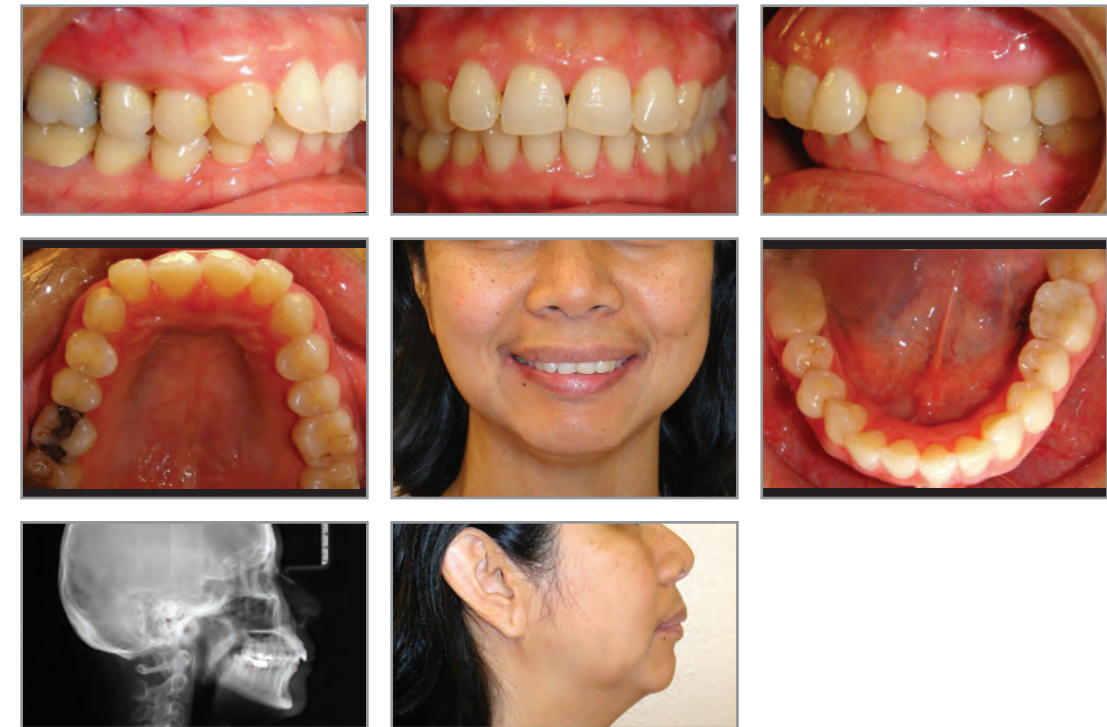

BEFORE



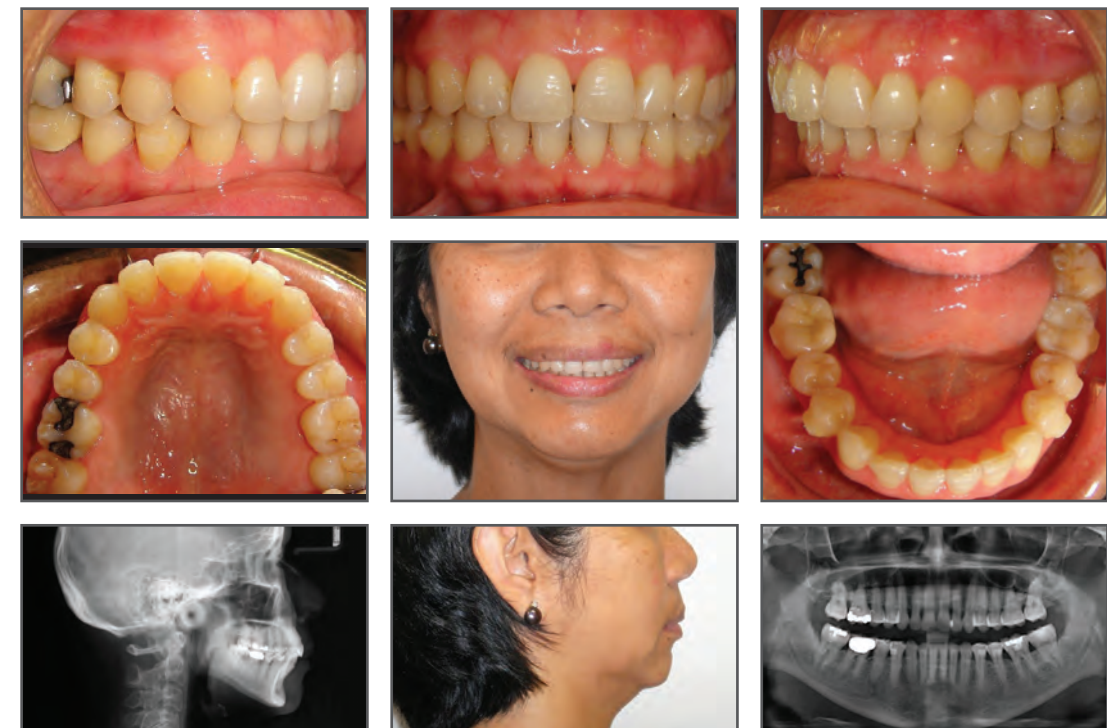

AFTER